Post-Laryngectomy Anatomical Changes and Methods of Voice

Blom-Singer®

The voice of experience since 1978



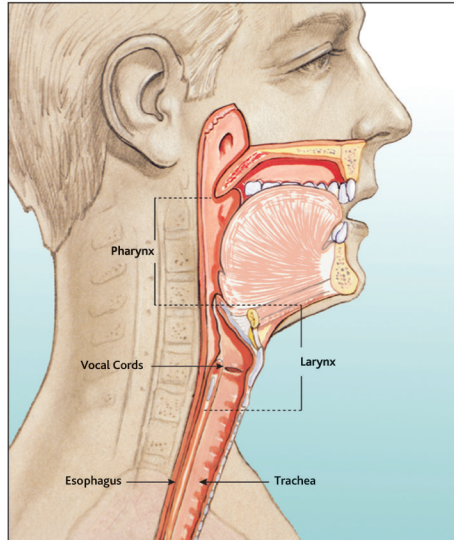

Pre-Laryngectomy



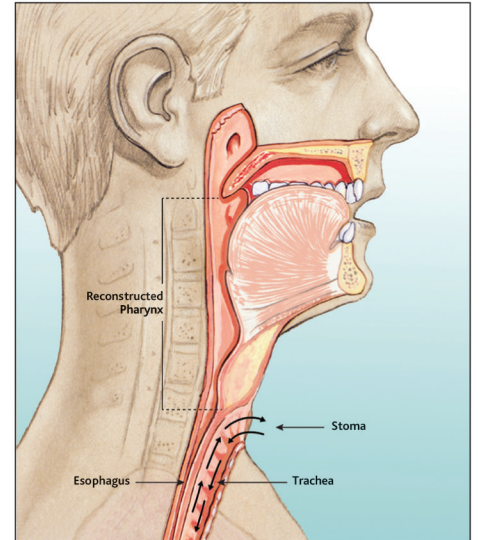

Post-Laryngectomy



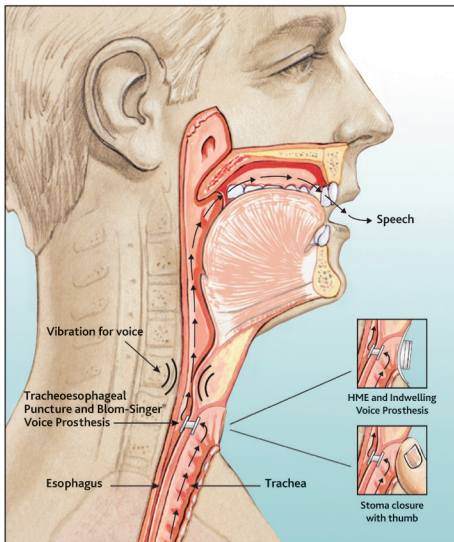

Tracheoesophageal Voice Prosthesis



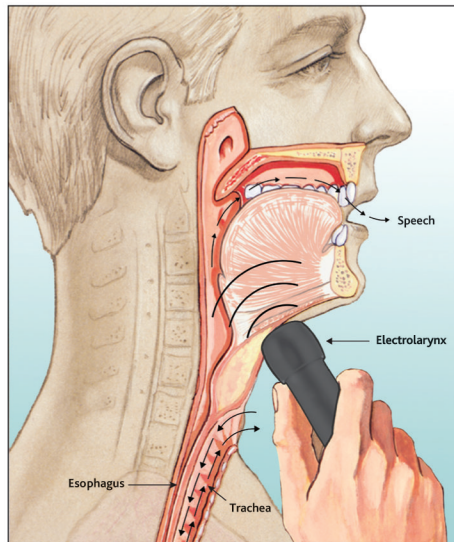

Artificial Larynx



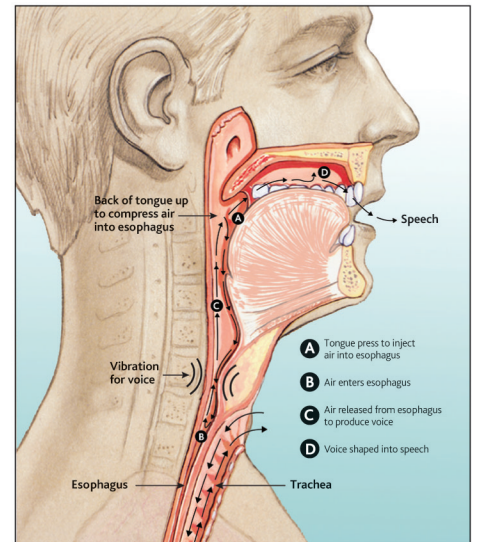

Esophageal Speech

INHEALTH
TECHNOLOGIES®

Pre-Laryngectomy

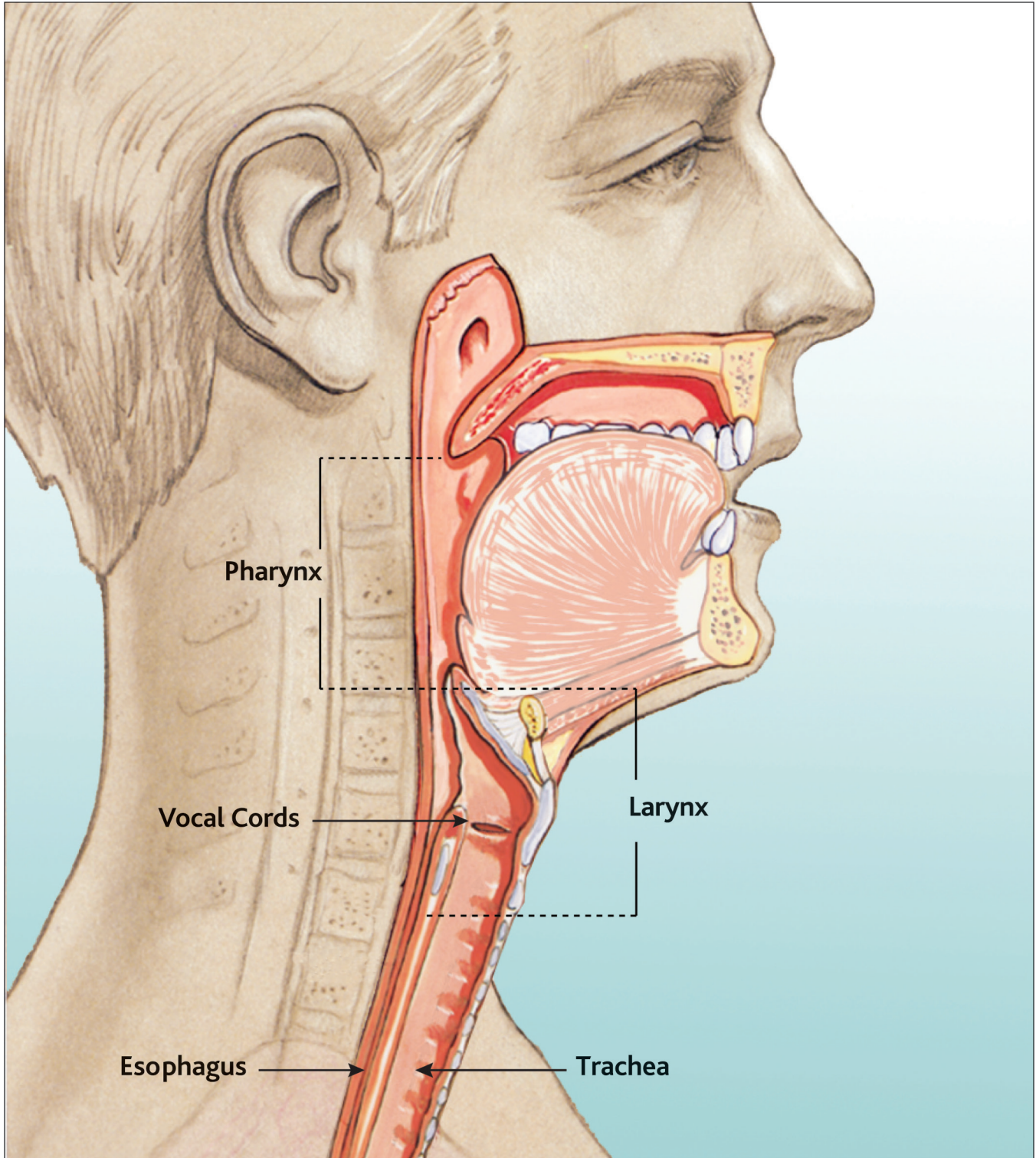

Notes:

INHEALTH
TECHNOLOGIES®

Blom-Singer®

Post-Laryngectomy

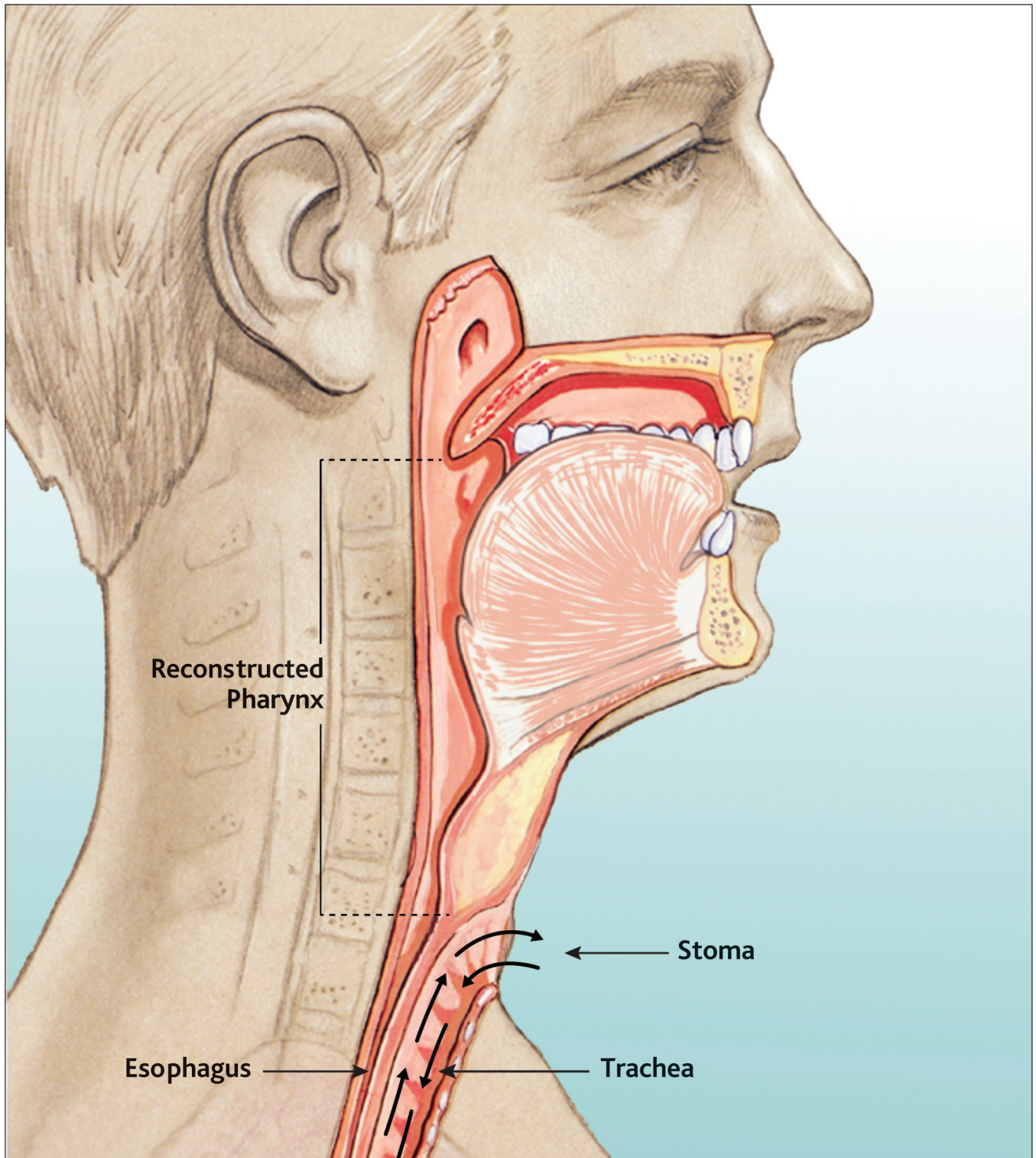

Notes:

INHEALTH
TECHNOLOGIES®

Blom-Singer®

Tracheoesophageal Voice Prosthesis

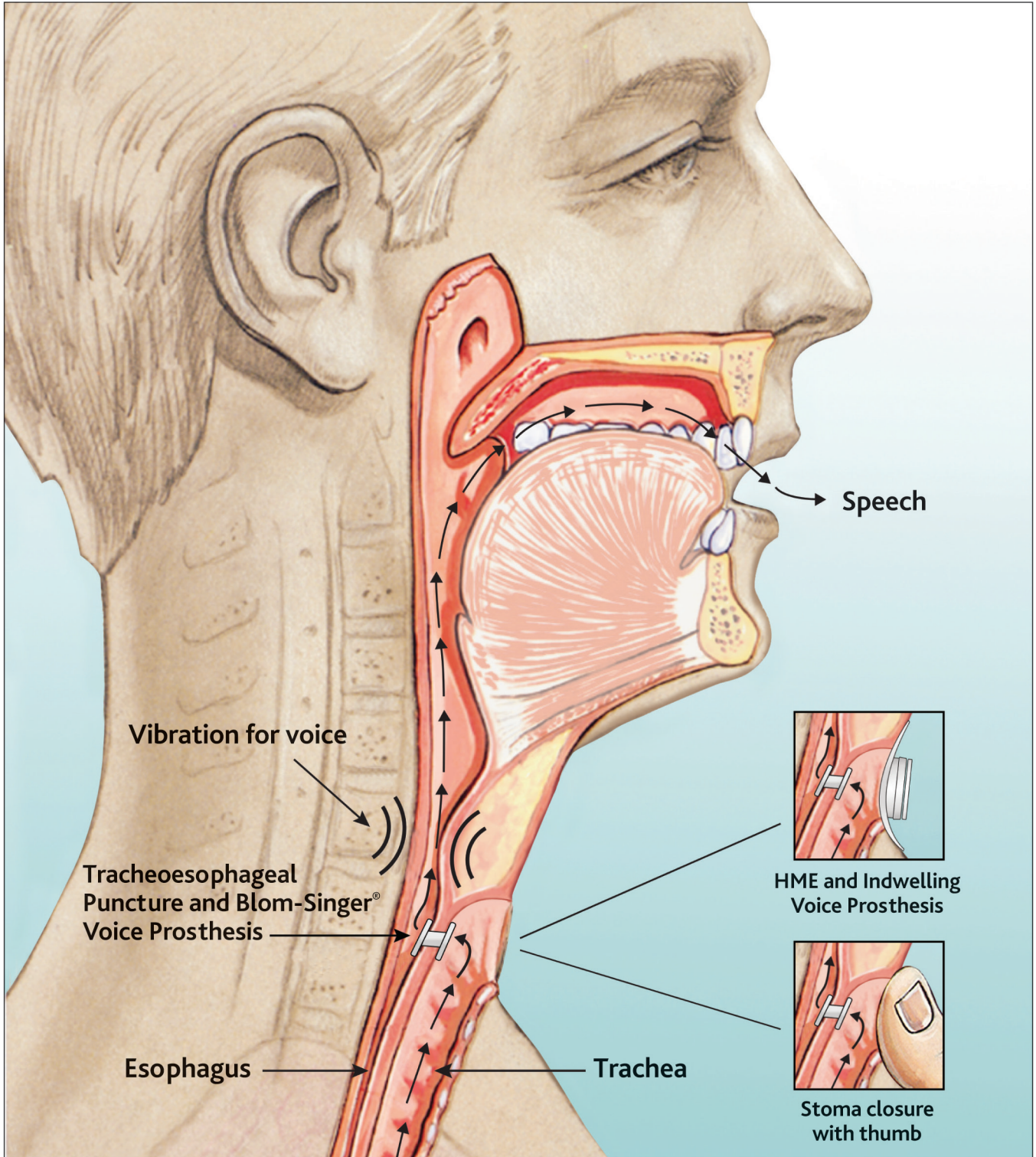

Notes:

INHEALTH
TECHNOLOGIES®

Blom-Singer®

Artificial Larynx

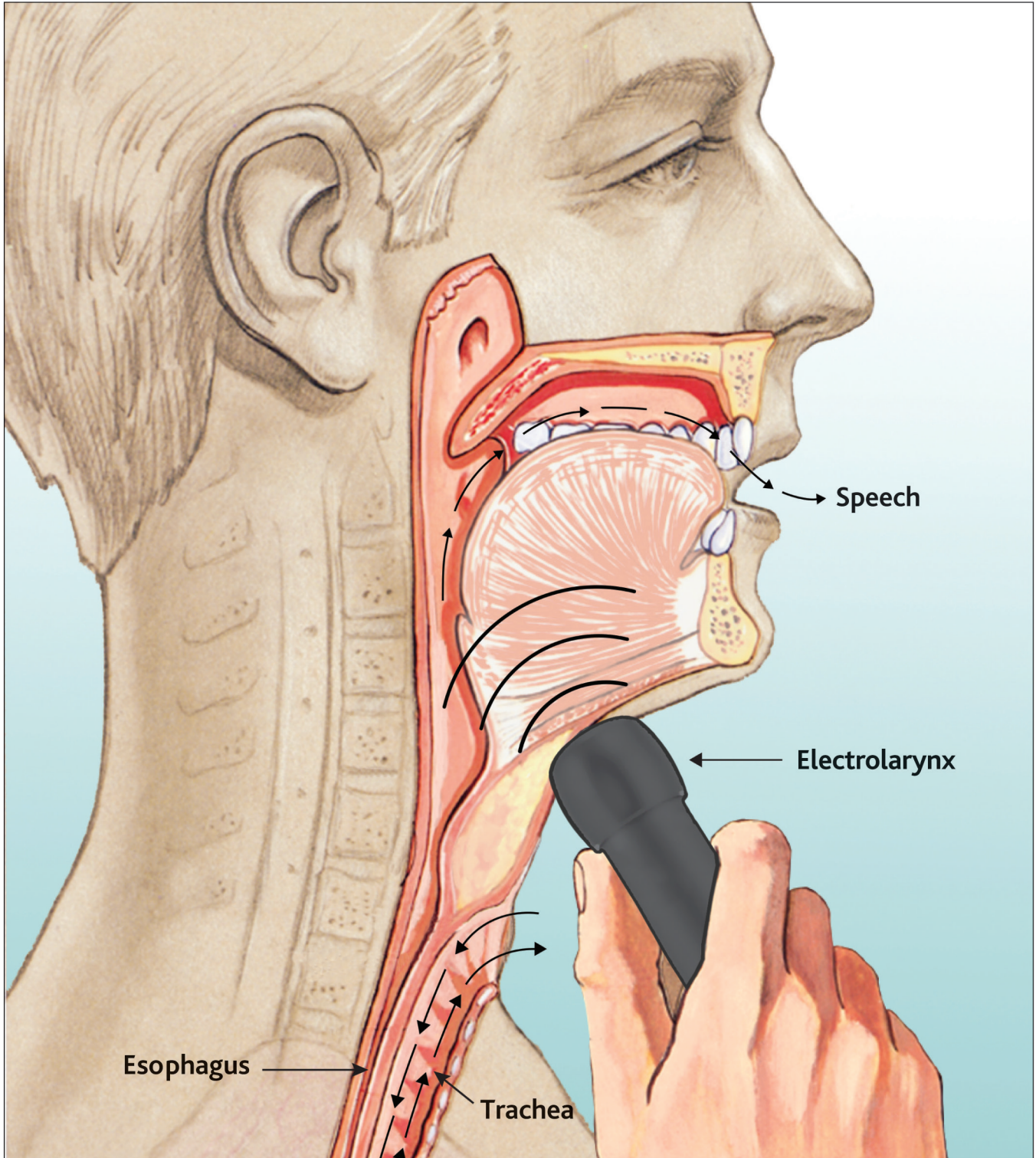

Notes:

INHEALTH
TECHNOLOGIES®

Blom-Singer®

Esophageal Speech



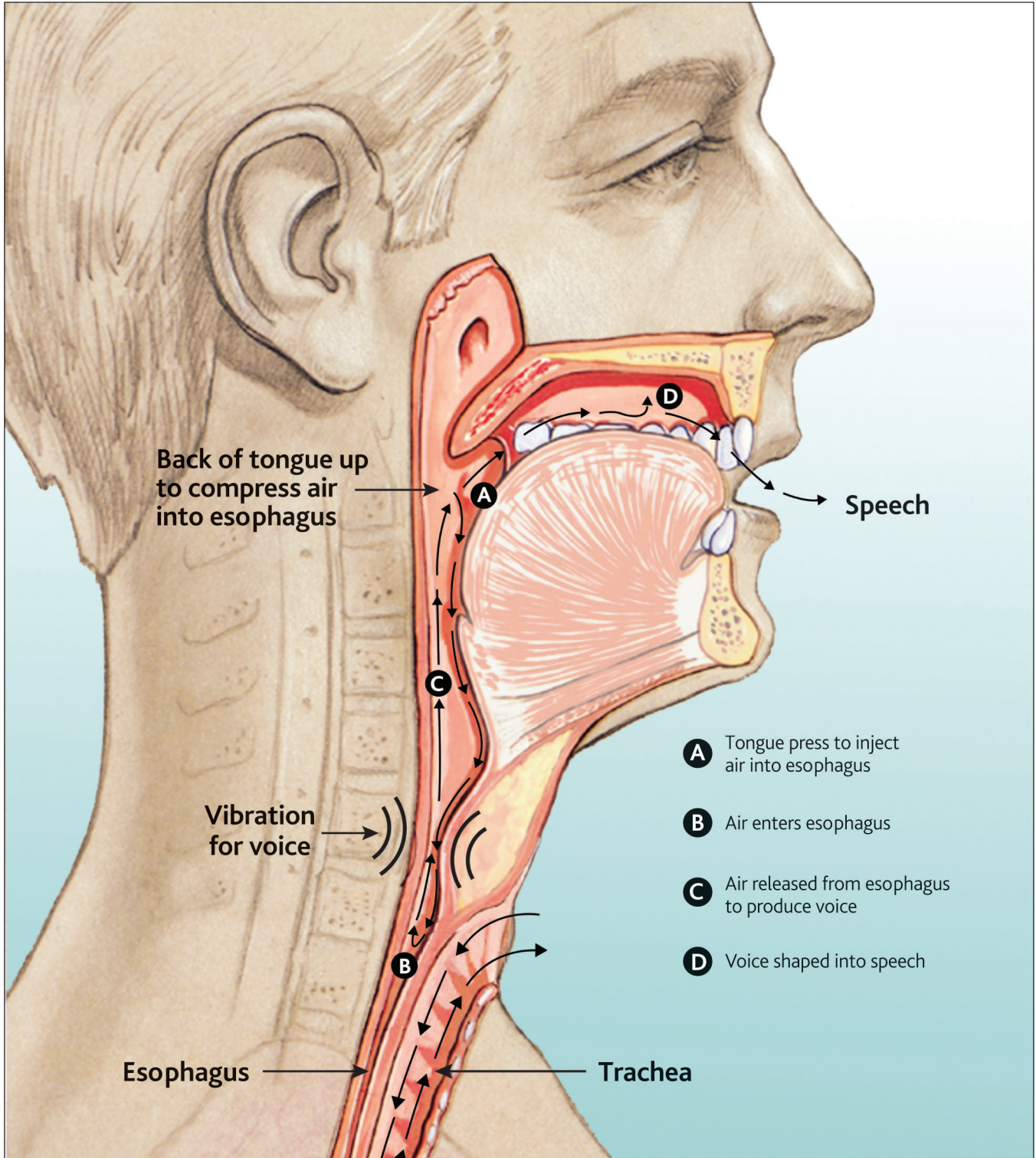

Notes:

INHEALTH
TECHNOLOGIES®

Blom-Singer®